hsr.org International Journal of Health Sciences and Research ISSN: 2249-9571

Review Article

www.ijhsr.org

# Congenital Adrenal Hyperplasia in Saudi Arabia

Nasir A.M. Al Jurayyan

Professor and Senior Consultant, Endocrine Division, Departments of Pediatrics, College of Medicine & King Khalid University Hospital, King Saud University, Riyadh, Saudi Arabia.

Received: 05/11/2016

Revised: 19/11/2016

Accepted: 22/11/2016

### ABSTRACT

Congenital adrenal hyperplasia (CAH) is an autosomal recessive disorder resulting from a deficiency of one of the enzymes necessary for cortisol synthesis. As a result, decreased cortisol synthesis, increased adrenocorticotropin (ACTH) hormone via negative feedback system and over production of the hormones prior to the enzymatic defect. It is not a rare disorder in Saudi Arabia, where more than 90% of cases are due to 21-hydroxylase deficiency. Variable clinical forms ranging from the severe classical CAH, associated with complete loss of enzyme function to the milder non-classical forms (NCAH) where encounter.

This review presents an overview of the various types of CAH in Saudi Arabia, particularly the most common type 21-hydroxylase deficiency, highlighting its epidemiology, clinical presentation, diagnosis and management.

*Keywords:* Congenital adrenal hyperplasia, cortisol deficiency, Androgen excess, epidemiology, Management, Saudi Arabia.

### **INTRODUCTION**

Congenital adrenal hyperplasia (CAH) is a group of autosomal disorders that result from the deficiency of one of the enzymes required for cortisol production, (figure 1) and the consequent accumulation of steroid intermediates proximal to the enzyme defect. There is increased adrenocorticotropic hormone (ACTH) secretion which is leading to increased synthesis of adrenal androgens and also cortical hyperplasia.

There are two common and three rare forms of CAH. The common forms are caused by defects in either CYP21A2 (21hydroxylase) or CYP 11B1 (11-Bhydroxylase). An additional CAH is caused by mutations that affect either the 17 Bhydroxylase, 17, 20 lyase or both activities encoded in the CYP 17 A1 gene. <sup>(1-13)</sup>

In this review, we present an overview of the enzymatic defects resulting

in congenital adrenal hyperplasia in Saudi Arabia, particularly the most common 21hydroxylase deficiency.

#### Epidemiology

In Saudi Arabia, there are no precise data on the prevalence of the disease; however, there are impression fostered by clinical experience and local reports of congenital adrenal hyperplasia that this is (14-25) not an uncommon disease. А calculated incidence had been postulated, 1 in 5000, from the number of patients diagnosed with the disease among the at King Khalid University deliveries Hospital (KKUH) Riyadh Saudi Arabia. (15) Presently, the limited local newborn screening program supported such data. <sup>(26)</sup>

Newborn screening indicates a world-wide incidence of classical 21hydroxylase deficiency as 1 in 13000 to 154000 live births. Incidences vary among different populations, ranging from 1 in 600 live births in Yupik Eskimo of Alaska to1 in 5000 live births in Saudi Arabia and 1 in 23000 Zealand. lives in New The prevalence frequency of non-classical 21hydroxylase deficiency is considered to be higher, 1 in 1000 in white populations, and even higher among selected groups, such as Ashkenezi Jews. Prevalence of non-classical CAH is 1 in 27, for Askenazi Jew, 1 in 40 for Hispanics, 1 in 50 for Yogoslavs, 1 in 300 for Italians, 1 in 282 for Yupik Eskimos of Alaska and 1 in 100 in a heterogenous New York population. The fertility rate among infected females with non-classicla CAH is reported to be 50%. <sup>(27-29)</sup>

## **Molecular (Genetic) Studies**

The phenotype expression of different CAH forms depends on the underlying enzymatic defect. Steroid 21hydroxylase (CYP P21 A2) and 11 Bhydroxylase (CYP 11 B1) deficiencies only affect adrenal steroidogenesis, whereas 17  $\alpha$ -hydroxylase (CYP 17 A1) and 3-betahydroxysteroid-degydrogenase type 2 (HSD 3B2) also impair gonadal steroid biosynthesis. p450 oxidoreductase deficiency (PORD) manifests with apparent combined CYP17 A1 - CYP 21A2 deficiency. In contrast to other CAH forms, PORD also causes skeletal malformations and genital ambiguity in both sexes. Three additional enzymatic defects have been classified traditionally as CAH. Steroidogenic acute regulatory protein (star) deficiency results in congenital lipoid adrenal hyperplasia (CLAH), and has the unique feature of adrenal and gonadal lipid accumulation. P450 side-chain cleavage (CYP 11A1) deficiency resembles the CLAH phenotype, but patients have normal sized or absent adrenals. Aldosterone synthase (CYP 11B2)

Deficiency manifests with isolated aldosterone deficiency and normal cortisol synthesis. Bearing in mind, genetic testing would assist accurate diagnosis of the affected individuals, it could be also used to identify carriers and, hence, used in genetic counseling. In Saudi Arabia, there were limited studies in this field so far. <sup>(19,25,30-33)</sup>

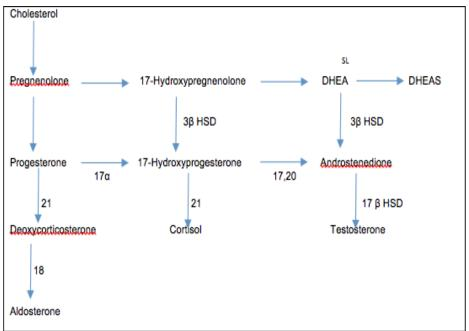

Fig. 1: Schematic structure for biosynthesis of adrenal cortex hormones (glucocorticoids, mineral-corticoids and sex steroid hormone)

# **Clinical Presentation**

Family history is important in a community with increased consanguineous matings. <sup>(34-36)</sup> The clinical phenotype of CAH depends on the nature and severity of the enzyme

deficiency. Although the presentation varies according to chromosomal sex, the sex of the neonate with CAH is often initially useless because of the genital ambiguity as in the majority of our patients. In females

with severe CAH due to deficiencies of 21hydroxylase, 11 b-hydroxylase and 3-betahydroxysteroid-degydrogenase have ambiguous genitalia, i.e., classic virilizzing adrenal hyperplasia. Figure2 Females with milder deficiency of 21-hydroxylase may present later in childhood because of precocious puberty accompanied with advanced growth (simple virilizing adrenal hyperplasia), or even present in adolescence or adulthood with hirsutism and menstrual irregularity, as even infertility (nonclassic adrenal hyperplasia). Female patients with hvdroxvlase deficiencies 17 appear phenotypically female at birth, but do not develop breats or menstruate in adolescence, and even might present with hypertension. Males with 21 hydroxylase or 11B hydroxylase have normal male genitalia. In 21 hydroxylase deficiency, associated with salt-wasting, however, they can present with dehydration and shock (classic salt-wasting adrenal hyperplasia). Males with less severe deficiencies of 21-hydroxylase, present later in childhood with precocious puberty accompanied with accelerated linear growth (simple virilizing adrenal hyperplasia). Males with steriodogenic star deficiency, classic 3 beta hydroxysteroid dehydrogenase deficiency or 17 hydroxylase deficiency generally have ambiguous genitalia or female genitalia; they may be raised as girls and seek medical attention later in life because of hypertension or lack of breast development. (1-9,14-19)

### **Diagnostic Studies**

Diagnosis must be based on history and physical examination supported by the accumulation of ACTH-stimulated steroid precursors above the enzymatic block, with the exception of lipoid hyperplasia (P450 scc deficiency) in which almost no steroids are produced. Also, an experienced pediatric radiologist, as part of a multidisciplinary team, plays an important role as the sonographic appearance of the adrenal gland, the cerebriform appearance, is characteristic, (figure 3) and the internal genitalia can be determined. (figure 4) This can be supported by other modalities such as genitography, computed tomography (CT) scan, and magnetic resonance imaging (MRI). <sup>(37-46)</sup>

Metabolite 17-alphasuch as hydroxyprogesterone (17-OHP), androstenedione, dehydroepiandrosterone (DHEA), cortisol testosterone, aldosterone and renin should be assayed to determine the clinical variant of CAH. A profile of steroid metabolites is required to evaluate (2-5,11,47,48) the clinical cause of CAH. Aliuravyan has reported his experience from Saudi Arabia previously. (18,49)

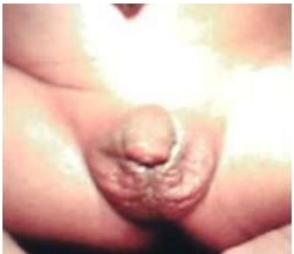

Fig. 2: A newborn baby girl (46 XX) with congenital adrenal hyperplasia due to 21 hydroxylase deficiency. Note: The fused labioscrotal folds and hypertrophy of clitoris

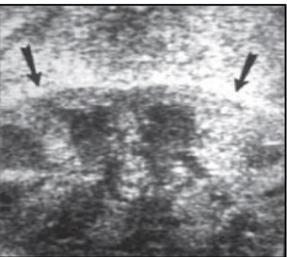

Fig. 3: Abdominal Ultrasonography, showing enlarged adrenal glands, with the typical cerebriform appearance. She was diagnosed to have congenital adrenal hyperplasia due to 21alpha-hydroxylase deficiency.

### Management

The initial step in management starts with correct diagnosis. In suspected

individuals, serological studies including chromosomal analysis, if indicated, and various hormonal and biochemical tests to define the nature of deficiency should be undertaken, in addition to the appropriate radiological investigations. The medical therapy (hormonal) aims to prevent the serious consequence of adrenal crisis and shock resulting from cortisol and mineralocorticoid deficiency. Appropriate sex assignment is crucial to prevent the adverse psychological consequences. (50-52) Patients with dehydration, hyponatremia or hypokalemia and a possible salt-wasting form of adrenal hyperplasia should receive an intravenous (IV) bolus of isotonic sodium chloride solution (20 ml/kg) over the first hour, as required, to restore their vascular volume and blood pressure. This dosage may be repeated if the blood pressure remains low. Dextrose must be administered if the patient is hypoglycemic and must be included in the rehydration fluid after the bolus dose to prevent hyperglycemia. After samples are obtained to measure electrolyte, blood sugar, cortisol, aldosterone, and 17 hydroxyprogesterone (17-OHP) concentrations, the patient should

be treated with glucocorticoids based on suspected adrenal insufficiency. Treatment should not be withheld. After the patient's condition is stabilized, treat patient with long term glucocorticoids or aldosterone replacement (or both), depending on which enzyme is involved and on whether cortisol and/or aldosterone synthesis is affected, i.e., oral hydrocortisone, 10-15 mg/m<sup>2</sup>/kg, in 2-3 divided doses, and a stress dose must be given during surgery or severe acute illness. The florinef (9  $\alpha$  Ff) is often administered orally in a dose of 50-200 microg/day accompanied by 1-2 grams of sodium chloride. Suppression of puberty with longgonadotropin-releasing acting hormone agonists while simultaneously (GnRH) stimulating growth with growth hormone might be indicated. <sup>(3-10,12,13,40,53-55)</sup>

Surgical correction is a complex clinical situation that requires a multidisciplinary approach. The type of surgical repair performed must be tailored according to each individual patient's anatomy. Reconstruction is generally initiated between the age of 3 and 6 months. (3-10,56-65)

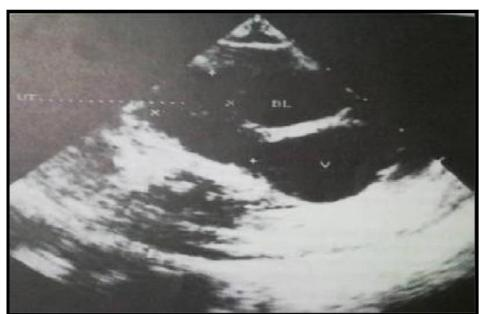

Fig. 4: 1 Pelvic ultrasonography of a patient with 46XX DSD, showing a uterus. She was diagnosed with congenital adrenal hyperplasia, 21-alpha-hydroxylase deficiency.

#### **Special Issues**

Prenatal diagnosis and treatment with oral dexamethasone given to the mother has been implemented for more than 25 years and was successful in ameliorating genital ambiguity in all pregnancies at 25%

risk for classical CAH. <sup>(66-76)</sup> In utero genespecific diagnosis guides the treatment of the affected female fetus.

Fertility in females with congenital adrenal hyperplasia due to 21 hydroxylase deficiency reduced especially in classic saltwaster. (77,78) Several factors have been suggested such as androgen excess, secondary polycystic ovaries syndrome, and psycho-social factors. Adequate glucocorticoid therapy and improvement of surgical and psychosocial management could contribute to optimize fertility. Majority of our female patients have irregular menstrual cycles and polycystic ovary, however, one with simple virilizing CAH, had successfully conceived with a good outcome. However, fertility in males is poorly studies. While in one series showed normal fertility, others reported substantially reduced fertility. (79-81)

Testicular adrenal rest tumours increase with age in CAH. The prevalence of these tumours is variable, ranging from 30-95% of patients depending on the selection of patients and methods of detection. Their impact on fertility has not yet completely established. Four of our six patients whom we studied demonstrated testicular adrenal rest tumours, (unpublished data) and indicated the poor control. (81-87) Finally, the future guidelines and strategies in the management of children with congenital adrenal hyperplasia could prevent the long-term consequences of the disease. <sup>(88)</sup>

# ACKNOWLEDGEMENT

The author would like to thank Ms. France Eleanor Solomon for typing the manuscript, and extend his thanks and appreciations to Miss Hadeel Nasir Al Jurayyan for her help and technical support.

# REFERENCES

- New MI; Congenital adrenal hyperplasia. In De Groot LJ editor; Endocrinology. 3<sup>rd</sup>edition. Saunders, Philadelphia, 1995: 1813-1835.
- 2. Miller WL; Congenital adrenal hyperplasia. EndocrinolMetabClin

North Am., 1991; 20: 721-749.

- Merke DP, Bornstein SR; Congenital adrenal hyperplasia. Lancet, 2005; 365(9477): 2125-2136.
- 4. Levine LS; Congenital adrenal hyperplasia. Pediatr Rev., 2000; 21(8): 159-171.
- Clayton PE, Miller WL, Oberfiled SE, Ritzen EM, Sippell WG, Speiser PW; Consensus statement on 21-hydroxylase deficiency from the European Society for pediatric Endocrinology and the Lawson Wilkins Pediatric Endocrine Society. Horm Res., 2002; 58; 188-195.
- 6. Speiser PW, White PC; Congenital adrenal hyperplasia due to steroid 21hydroxylase deficiency. ClinEndocrinol., 1998; 49(4): 411-417.
- Antal Z, Zhou P; Congenital adrenal hyperplasia: diagnosis, evaluation and management. Pediatr Rev., 2009; 30(7): 49-57.
- 8. White PC, Speiser PW; Congenital adrenal hyperplasia due to 21 hydroxylase deficiency. Endocr Rev., 2000; 21(3): 245-291.
- Bachelot A, Chakthoura Z, Rouxiel A, Dulon J, Touraine P; Classical forms of congenital adrenal hyperplasia due to 21 hydroxylase deficiency in adults. Horm Res., 2008; 69(4): 2013-2211.
- Miller WL; Genetics, diagnosis and management of 21-hydroxylase deficiency. J ClinEndocrinolMetab., 1994; 28: 241-246.
- 11. Speiser PW, White PC; Congenital adrenal hyperplasia. N Engl J Med., 2003; 349: 776-788.
- 12. Ogilivie CM, Crouch NS, Rumsby G et al, Congenital adrenal hyperplasia in adults: A review of medical, surgical, and psychological issues. Cllin Endocrind 2006; 64; 2-11.
- Speiser PW, Azziz R, Baskin LS, et al Congenital adrenal hyperplasia due to steroid 21-hydroxylase deficiency: an Endocrine society clinical practice guidelines. J ClinEndocrinolMetab 2010; 95; 4133-4160.
- 14. Abdullah MA, Katugampola M, Al-Habib S, et al.; Ambiguous genitalia: medical, socio-cultural and religious factors affecting management in Saudi Arabia. Ann TropPediatr., 1991; 11(4): 343-348.

- 15. Al Jurayyan NA, Al Herbish AS, Abo Bakr AM, et al.; Congenital adrenal hyperplasia in a referral hospital in Saudi Arabia: epidemiology, pattern and clinical presentation. Ann Saudi Med., 1995; 15(5): 447-450.
- 16. Salman H, Abanamy A, Ghassan B, Khalid M; Congenital adrenal hyperplasia. Ann Saudi Med., 1991; 11(1): 9-14.
- Al Herbish AS, Al Jurayyan NA, Abo Bakr AM, Abdullah MA; Congenital adrenal hyperplasia due to 21hydroxylase deficiency: consequences of delayed diagnosis – can it be prevented. Saud Med J., 1996; 17(1): 66-69.
- Al Jurayyan NA; Congenital adrenal hyperplasia due to 11 B-hydroxylase deficiency in Saudi Arabia: Clinical and biochemical characteristics. Acta Paediat1995; 84 (6): 651-654.
- 19. Bin Abbas BS, Al Sakati NA, Al Ashwal AA; Congenital adrenal hyperplasia due to 3 betahydroxysteroid dehydrogenase type II deficiency in 4 Saudi children. Long term follow up. Saudi Med J 2004 25(9):1293-1295.
- 20. Al Jurayyan NA, Al Issa SD Al Omran HI, Al Otaibi HM, Babiker AM; 3 Bhydroxysterodehydrogenase deficiency congenital adrenal hyperplasia: A rare disorder in Saudi Arabia. Int J Current Res 2015; 7(4): 15119-15122.
- 21. Bin Abbas BS, Sakati NA, Al Ashwal AA; Gender identity in congenital adrenal hyperplasia secondary to 11-hydroxylase deficiency. Ann Saudi Med 2006; 26(3): 339-341.
- Othman M. Al Ali N. Aljyar L; Congenital adrenal hyperplasia – case report. Webmed Central obstetrics and gynecology 2014;5(5); wmc004642 doi: 10.9754/journal.wmc 2014:004642.
- 23. Al Mulhim AN, Kamal HM; Ambiguous genitalia in neonates: A 4 year perspective study in a localized area. East Mediterranean Health Journal 2010; 16(2):214-217.
- 24. Bin Abbas BS, Al Humaida D, Al Sagheir A, Qasem E, Almohanna M, Al Zahrani AS; Divergent gender identity in three siblings with 46 xx karyotype and severely virilizing congenital

adrenal hyperplasia caused by a novel CYP 11B1 mutation. Endocrine Practice 2014; 20(10); e191-197.

- 25. Al Mehthel M, Qasem E, Al Zahrani AS; Congenital adrenal hyperplasia due to a previously undescribed homozygous mutation in 17-Alpha-Hydroylase (CYP17A1) Gene. Endocrine Society's 96<sup>th</sup> annual meeting and expo. June 21-24, 2014, Chicago.
- 26. National Newborn Screening Program; Ministry of Health Report 2012. Saudi Arabia, 2014.www.nc@moh.gov.sa
- 27. Pang S, Wallace MA, Hofman L, Thuline HC, Dorche C, Lyon IC et al.; Worldwide experience in newborn screening for classical congenital adrenal hyperplasia due to 21hydroxylase deficiency. Pediatrics, 1988; 81(6): 866-874.
- 28. Van der Kamp HJ, Wit JM; Neonatal screening for congenital adrenal hyperplasia. Eur JEndocrinol., 2004; 151 (S3): 71-75.
- 29. White PC; Neonatal screening for congenital adrenal hyperplasia. Nat Rev Endocrinol., 2009; 5(9): 490-498.
- New MI, Abraham M, Gonzalez B et al; Genotype-phenotype correlation in 1507 families with congenital hyperplasia owing to 21-hydroxylase deficiency. ProcNatlAcadSci, USA 2013; 110:2611-2618.
- 31. Al Agha A, Ocheltree A, Al Tamimi M. Association between genotype, clinical presentation, and severity of congenital adrenal hyperplasia: a review. Turk J Pediatr 2012; 54; 323-332.
- 32. Mohamed S, El Kholy S, Al Jurayyan N, Al Nemri AM, Abu Amero KK; A CYP 21 A2 gene mutation in patients with congenital adrenal hyperplasia. Molecular genetic report from Saudi Arabia. Saudi Med J., 2015; 36(1): 113-116.
- 33. Al Qahtani MA, Shati AA, Zou m et al;
  A Novel Mutation in the CYP11B1 Gene Causes Steroid 11β-Hydroxylase Deficient Congenital Adrenal Hyperplasia with Reversible Cardiomyopathy. Int J Endocrinol 2015; 2015 Article ID 595164, 5 pages http://dx.doi.org/10.1155/2015/595164
- 34. Saedi-Wong S, Al Frayh AR, Wong HYH; Socio-Economic Epidemiology

307

of Consanguineous Matings in the Saudi Arabian Population.J Asian Afr Studies 1989; 42:247-52.

- 35. El Mouzan ME, Al Salloum AA, Al Herbish AL, Qurachi MM, Al Omar AA; Regional variations in the prevalence of consanguinity in Saudi Arabia. Saudi Med J 2007; 28:1881-1884.
- 36. Al Jurayyan NA, Osman HA; The increased prevalence of congenital adrenal hyperplasia in Saudi Arabia: the role of consanguinity and multiple siblings involvement. Eur J Res Med Sci., 2015; 3(1): 31-34.
- 37. Al Alwan I, Navarro O, Daneman D, DanemanA; Clinical utility of adrenal ultrasonography in the diagnosis of congenital adrenal hyperplasia. J Pediatr., 1999; 135: 71-75.
- Chi C, Lee Hc, Neely EK Ambiguous genitalis in the Nevborn Neo Review 2008; 9(2) : e 78-84
- Avni EF, Rypens F, Smet MH, Galetty E;Sonographic demonstration of congenital adrenal hyperplasia in the neonate : the cerebriform pattern. PediatrRadiol., 1993; 23(2): 88-90.
- 40. Forest MG; Recent advances in diagnosis and management of congenital adrenal hyperplasia due to 21-hydroxylase. Human reproduction Update, 2004; 10(6): 469-485.
- 41. Chambrier ED, Heinrichs C, Avni FE. Sonographic appearance of congenital adrenal hyperplasia in utero J Ultrasound Med 2002; 21(1):97-100
- 42. Al Jurayyan NA; Imaging of disorders of sex development. Ann Saudi Med., 2013; 33(4) 363-367.
- 43. Al Jurayyan NA, Al Jurayyan RM, Mohamed SH, Babiker AM, Al Otaibi HM. Radiological imaging of disorders of sex development (RSD). Sud J Pediatr 2013; 13(10-16)
- 44. Al Jurayyan NA, Pated PT, Al Herbish AS, Abdullah MA, Abobaker AM, Al Rabeeah AA. Ambiguous genitalia; comparative role of pelvic ultrasonography and genitography. Ann Trop Pediatr 1995; 15(3):203-7.
- 45. Al Jurayyan NA, Al Jurayyan RN, Al Haboob AA, Al Harbi S, Al Kabyer MA, Al Bader FB, Al Boukai A. Radiological imaging in paients with 46

XY disorders of sex development (DSD): A 25 years experience from the major teaching hospital Sch J App Med Sci 2014; 2 (6B) 2063-2067.

- 46. Biswas K, Kapool A, Karak A et al. Imaging intersex disorders. J PediatrEndocrinolMetab 2004; 17(6): 841-845.
- 47. Cutler GB Jr., Laue L; Congenital adrenal hyperplasia due to 21 hydroxylase deficiency. N Engl J Med., 1990; 323(26): 1806-1813.
- 48. Maitra A, Shirwalkar H; Congenital adrenal hyperplasia. Biochemical and molecular perspectives. Indian J Experimental Biology, 2003; 41(7): 701-709.
- 49. Al Jurayyan NA; Congenital adrenal hyperplasia in Saudi Arabia. The biochemical characteristics. Int J Health Sci Res., 2015; 5(5): 98-102.
- 50. Consensus statement on intersex issue no. 176 Saudi Arabia. The senior ulama council 1992.
- 51. Al Herbish AS, Al Jurayyan NA, Abobaker AM, et al. Sex reassignment: A Challenging problem; Current medical and Islamic guidelines. Ann Saudi Med 1996; 16(1):12-15.
- 52. Al Jurayyan NAM. Sex-assignment and reassignment: A pediatric endocrinologist perspective: more than three decades of experience. Sch J App Med Sci 2015;3(5C): 2024-2032.
- 53. Otten BJ, Stikkelbroeck MML, Claahsen-van der Grinten HL, Hermus ARMM. Puberty and fertility in congenital adrenal hyperplasia. Abnormalities in puberty 2015;8:54-56.
- 54. Lamberts SW, Bruining HA, De Jong FH; Corticosteroid therapy in severe illness. N Eng J Med., 1997; 337: 1285-1292.
- 55. Lin-Su K, Harbison MD, Lekarer O et al. Final adult height in children with congenital adrenal hyperplasia treated with growth hormone. J. ClinEndocrinolMetab 2011; 96:1710-1717.
- 56. Coran AG, Polley TZ (Jr). Surgical management of ambiguous genitalia in the infant and child. J pediatrSurg 1991;26(7): 812-820.
- 57. Donahoe PK, Gustafson ML; Early onestage surgical reconstructive of the

extremely high vaginal patients with congenital adrenal hyperplasia. J Pediatr Surg., 1994; 29(2): 357-58.

- 58. Farkas A, Chertin B; Feminizing genitoplasty in patients with 46 XX. Congenital adrenal hyperplasia. J PediatrEndocrinolMetab., 2001; 14(6): 13-22.
- 59. Seyam RM, Bissada NK, Abdul-Aaly M, Sakati NA, Al Taweel W, Al Khudair WK. Long-term outcome of genital resonctruction of middle eastern woman with congenital adrenal hyperplasia. Urol Ann 2013;5(4):277-282.
- 60. Eckoldt-Wolke F; Timing of surgery for feminizing genitoplasty in patients suffering from congenital adrenal hyperplasia. Endocr Dev., 2014; 27: 203-209.
- 61. Gonzalez R, Ludwikowski B. Should the genitiplasty of girls with CAH be done in one or two stages? Frontiers in pediatrics 2014;1(54):1-2.
- 62. Yankoric F, Cherian A, Steven L, Mather A, Cuckaw P. Current practice in feminizing surgery for congenital adrenal hyperplasia: a specialist surgery. J PediatrUrol 2013;9(6)1103-7.
- 63. Sturm RM, Durbin-Johnsen B, Kurzrock EA; Congenital adrenal hyperplasia: Current surgical management at academic medical centers in the United States. J Urol., 2015; 193(5 Suppl):1796- 801.
- 64. Poppas DP; Clitroplasty in congenital adrenal hyperplasia. Ad Exp Med Biol., 2011; 707: 49- 50.
- 65. Shoeir HM, El Ghazaly WM, Badrawy AT, El Zeiny M; Feminizing genitoplasty in congenital adrenal hyperplasia: the value of urogenital sinus mobilizing. Ann Pediatr Surg., 2012; 8(4): 111- 115.
- 66. Carlson AD, Obeid JS, Kanellopoulou N, Wilson RC, new MF .congenital adrenal hyperplasia: uptake on prenatal diagnosis and treatment J steroid BiochemMolBiol 1999 ; 69(1-6):19-29
- 67. Al Herbish AS; Prevention of ambiguous genitalia in congenital adrenal hyperplasia. Ann Saudi Med., 1996; 16(3): 320-322.
- 68. New MI, Carlson A, Obeid J, Marshall I, Cabrera MS, Goseco A et al.; Prenatal

diagnosis for congenital adrenal hyperplasia in 532 pregnancies. J ClinEndocrinolMetab., 2001; 86(12): 5651-5657.

- 69. Ritzen EM; Prenatal treatment of congenital adrenal hyperplasia: a commentary. Trends EndocrinolMetab., 1998; 9(7): 293-295
- 70. Meyer-Bahlbury HF, Dolezal C, Haggerty R, Silverman M, New MI; Cognitive outcome of offspring from dexamethasone-treated pregnancies at risk for congenital adrenal hyperplasia due to 21-hydroxylase deficiency. Eur J Endocrinol., 2012; 167(1): 103-110.
- 71. Nimkarn S, New MI; Prenatal diagnosis and treatment of congenital adrenal hyperplasia. Horm Res., 2007; 67: 53-60.
- 72. Pang SP, Clark AT, Freeman LC et al.; Maternal side effects of prenatal dexamethasone therapy for fetal congenital adrenal hyperplasia. J ClinEndocrinolMetab., 1992; 75(1): 249-253.
- 73. MercèFernández-Balsells M, Muthusamy K, Smushkin G, Lampropulos JF, Elamin MB, Abu Elnour NO et al.; Murad MH; Prenatal dexamethasone use for the prevention of virilization in pregnancies at risk for classical congenital adrenal hyperplasia because of 21- hydroxylase (CYP21) deficiency: a systematic review and meta-analyses. ClinEndocrinol., 2010; 73(4): 436-444.
- 74. Speiser PW, New MI; Prenatal diagnosis and treatment of congenital adrenal hyperplasia. J Pediatr Endocrinol., 1994; 7(3):183-190.
- 75. Nimkarn S, New MI; Prenatal diagnosis and treatment of congenital adrenal hyperplasia. PediatrEndocrinol Rev., 2006; 4(2): 99-105.
- 76. Tajima T, Fujieda K; Prenatal diagnosis and treatment of steroid 21-hydroxylase deficiency. ClinPediatrEndocrinol., 2008; 17(4): 95-102.
- 77. Hagenfeldt K, Janson PO, Holmdahl G, Falhammar H, Filipsson H, Frisen L et al.; Fertility and pregnancy outcome in women with congenital adrenal hyperplasia due to 21- hydroxylase deficiency. Hum Reprod., 2008; 23(7): 1607-1613.

- 78. Mulaikal RM, Migeon CJ, Rock JA; Fertility rates in female patients with congenital adrenal hyperplasia due to 21-hydroxylase deficiency. N Engl J Med., 1987; 316(4): 178-182.
- 79. Claahsen-Vander Grinten HL, Stikkelbroeck NM, Sweep CG, Hermus AR, Otten BJ; Fertility in patients with congenital adrenal hyperplasia. J PediatrEndocrinolMetab., 2006; 19(5); 677-685.
- Jaaskelainen J, Kiekara O, Hippelainen M, Voutilainen R; Pituitary gonadal axis and child rate in males with classical 21-hydroxylase deficiency. J Endocrinol Invest., 2000; 23(1): 23-27.
- 81. Bonaccorsi AC, Adler I, Figueiredo JG; Male infertility due to congenital adrenal hyperplasia: testicular biopsy findings, hormonal evaluation, and therapeutic results in three patients. Fertility and Sterility, 1987; 47(4): 664-670.
- 82. Claahsen-Vander Grenten HL, Sweep FC, Blickman JG, Hermus AR, Often BJ; Prevalence of testicular adrenal rest tumors in male children with congenital adrenal hyperplasia due to 21hydroxylase deficiency. Eur J Endocrinol., 2007; 157(3); 339-344.

- 83. Rich MA, Keating MA, Levin HS, Robert K; Tumours of the adrenogenital syndrome: an aggressive conservative approach. J Urol., 1995; 160(5): 1838-1841.
- 84. Cutfield R, Bateman JM, Odell WD; Infertility caused by bilateral testicular masses secondary to congenital adrenal hyperplasia (21- hydroxylase deficiency). Fertility and Sterility, 1983; 40(6): 809-814.
- 85. Tiryaki T, Aycan Z, Huecumenglu S, Atayurt H; Testis sparing surgery for steroid unresponsive testicular tumours of the congenital adrenal hyperplasia. PediatrSurg Int., 2005; 21(10): 853-855.
- 86. Ali HH, Sankari A, Arabi H. Testicular adrenal rest tumour or Leyding cell tumor? A report of a challenging case with literature review. Avicenna J Med 2013;3(1):15-19.
- 87. Babiker Am. A review and practical application of evidence based medicine (EBM):testicular adrenal rest tumour. Sudan J pediatr 2012;12(2):27-35.
- 88. Merke DP, Bornstein SR, Avila NA, Chrousos GP; Future directions in the study and management of congenital adrenal hyperplasia due to 21 hydroxylase deficiency. Ann Interm Med., 2002; 136(4): 320-324.

How to cite this article: Al Jurayyan NAM. Congenital adrenal hyperplasia in Saudi Arabia. Int J Health Sci Res. 2016; 6(12):302-310.

\*\*\*\*\*\*\*\*